Medical Quiz

Saeed Alhindi, MD, CABS, FRCSI*

A one-month-old male infant was presented with left side neck swelling since birth. The swelling is increasing in size with time and is associated with strider. The patient developed a fever two days prior to admission.

Look at the figures below and answer the following questions:

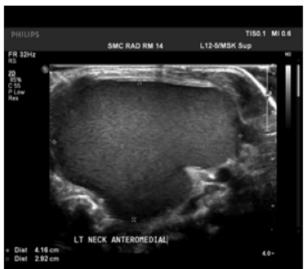

Figure 1

Figure 2

- Q1. What are the radiological tests used in figure 1 and figure 2?
- Q2. Describe the findings in figure 1 and figure 2.
- Q3. What are the two most likely differential diagnoses?

Answers on page 249

* Assistant Professor, Arabian Gulf University
Consultant Pediatric Surgeon
Department of Pediatrics
Salmaniya Medical Complex
P.O. Box 12, Manama
The Kingdom of Bahrain
E-mail: sjalhindi@gmail.com